

IMAGE 1

A 78 year old man is being seen for difficulty with urination.

pH- 6.5

protein-1+

blood-trace

glucose-negative

ketone-negative

bilirubin-negative

Identify the arrowed object.

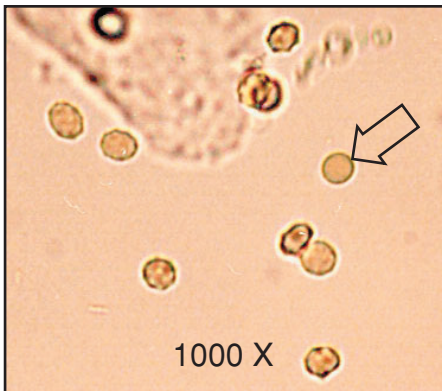

IMAGE 2

This 66 year old woman presents severe, intermittent flank pain.

pH- 7.0

protein-3+

blood-3+

glucose-negative

ketones-negative

bilirubin-negative

Identify the arrowed object.

UNGRADED EDUCATIONAL SAMPLE



EDUCATIONAL IMAGE

This 29 year old man is seen for pre-employment health evaluation.

pH- 6.5

protein-negative

blood- negative

glucose-negative

ketones-negative

bilirubin-negative

Identify the arrowed object.